

CCMV Centro di Chirurgia Miniinvasiva Veterinaria

Operatore:

Paziente:

CIRO

Setter Inglese1

ID:

Gastroscoopia

Data:

22.05.2012

Note :

Materiale plastico (
collare Scalibor)



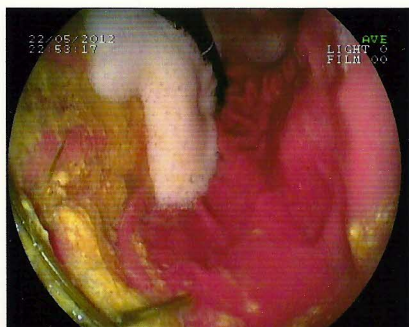

Image_001



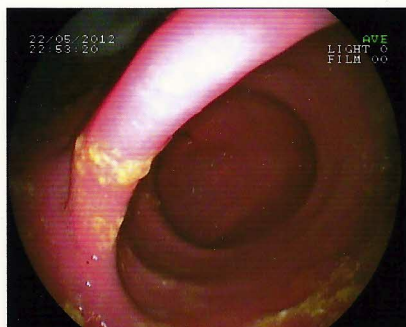

Image_002



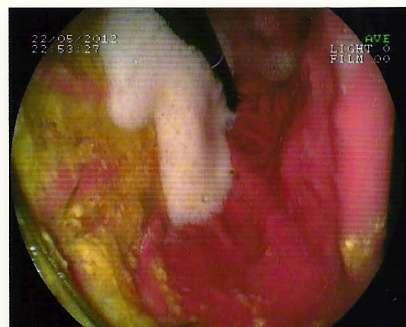

Image_003



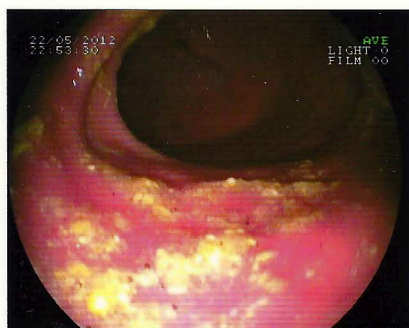

Image_004



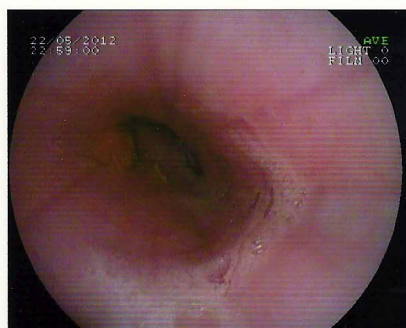

Image_005



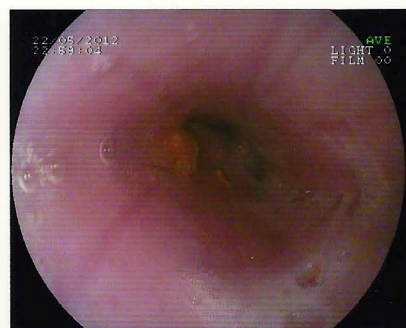

Image_006



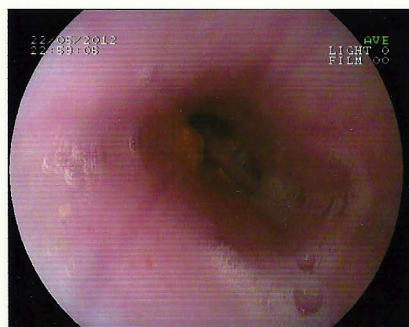

Image_007



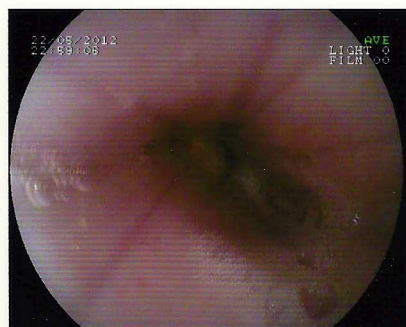

Image_008



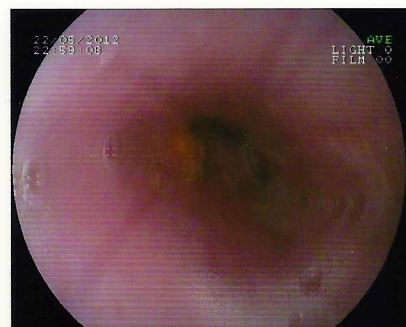

Image_009